

Available online at www.sciencerepository.org

Science Repository



Case Report & Review of the Literature

Adult Medulloblastoma Presenting with Extensive Supratentorial Metastasis with Radiographically Occult Infratentorial Disease: Case Report and Review of the Literature

Scott Seaman^{1*}, Karra Jones², Varun Monga³, Toshio Moritani⁴ and Taylor Abel^{4,5}

¹Department of Neurosurgery, University of Iowa Hospitals and Clinics, Iowa City, IA, USA

²Department of Pathology, University of Iowa Hospitals and Clinics, Iowa City, IA, USA

³Department of Internal Medicine, University of Iowa Hospitals and Clinics, Iowa City, IA, USA

⁴Department of Radiology, University of Iowa Hospitals and Clinics, Iowa City, IA, USA

⁵Department of Neurological Surgery, University of Pittsburgh, Pittsburgh, PA, USA

ARTICLE INFO

Article history:

Received: 25 December, 2019

Accepted: 8 January, 2020

Published: 30 January, 2020

Keywords:

Neuro-oncology

neurosurgery

neuropathology

ABSTRACT

This case represents the unique occurrence of supratentorial dissemination of medulloblastoma in the absence of overt cerebellar disease. The authors present the case of a 64-year-old man who presented with headaches and intractable nausea with imaging abnormality seen only in the bilateral caudate. Follow-up imaging studies revealed a cerebellar lesion later confirmed by biopsy to be medulloblastoma. Subsequent biopsy of the originally evaluated caudate lesion demonstrated histologically identical medulloblastoma. Medulloblastoma should be considered in cases of supratentorial masses of unclear origin and should prompt careful inspection of the posterior fossa.

© 2019 Scott Seaman. Hosting by Science Repository. All rights reserved

Introduction

Medulloblastoma is a highly malignant subtype of embryonal tumor made of primitive undifferentiated cells [1, 2]. While it is the second most common central nervous system malignancy in children comprising 15-20% of all pediatric brain tumors it comprises only 0.4-1.0% of adult brain tumors [3-8]. Headache, nausea, and vomiting are frequently the most common presenting symptoms; however, in older children and adults, ataxia can also occur [2].

Medulloblastoma typically presents as a midline cerebellar mass [2]. While metastatic disease of the spine, termed "drop metastases", is well described, medulloblastoma can also spread locally in the vermian and basilar cisterns as well as the subependymal regions of the lateral ventricles [2]. While rare, metastases outside the central nervous system can occur to bone, such as the calvarium or marrow of vertebrae or lymph nodes [9, 10]. Though supratentorial metastatic disease can occur in medulloblastoma, the presence of supratentorial metastasis in the

absence of apparent infratentorial disease is not described in the literature. In contrast, supratentorial medulloblastoma metastasis typically occurs in the presence of an obvious mass in the posterior fossa.

We present the unique case of a 64-year-old adult man with headaches and intractable nausea, with an MR signal abnormality in bilateral caudate heads without apparent infratentorial disease. Biopsies later demonstrated these lesions to be medulloblastoma after development of obvious cerebellar disease. To our knowledge, this is a unique presentation of medulloblastoma that reflects an uncommon but important pattern of disease spread.

Case Presentation

I Clinical Presentation

A 64-year-old man with a one-year history of intermittent nausea, vomiting, and progressive weight loss presented to our hospital for

*Correspondence to: Scott Seaman M.D., Department of Neurosurgery University of Iowa Hospitals and Clinics, 200 Hawkins Dr. Iowa City, IA 52242; E-mail: scott-seaman@uiowa.edu

evaluation. Over the past two months, his wife noticed he was more confused and had difficulties falling to one side. Subjectively, he complained of dizziness.

He was initially evaluated by his local gastroenterologist for nausea, vomiting, and weight loss, which led to the diagnosis of idiopathic gastroparesis. It was felt that this gastroparesis had led to malnutrition and Wernicke's encephalopathy. His nausea and vomiting recurred requiring hospitalization for dehydration and at one point placed on total parenteral nutrition for 3 months. Neurologic consultation was obtained for his increasing confusion and ataxic symptoms and MR imaging was obtained that demonstrated bilateral FLAIR signal intensity of the caudate head. The local neuroradiologist had attributed this finding to small vessel ischemic disease without other abnormality (Figure 1).

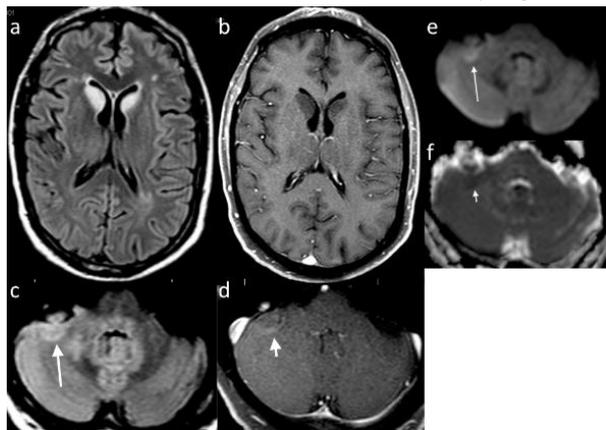

Figure 1: Initial Brain MRI. Axial T2 FLAIR (a) and T1 post-gadolinium (b) depicting signal change in the bilateral caudate head that does not enhance. Axial T2 FLAIR (c) long broad arrow at the cerebellar hemispheres show signal change in the right hemisphere with curvilinear enhancement (d) short broad arrow. There is restricted diffusion on DWI (e) long thin arrow and ADC Map (f) short thin arrow.

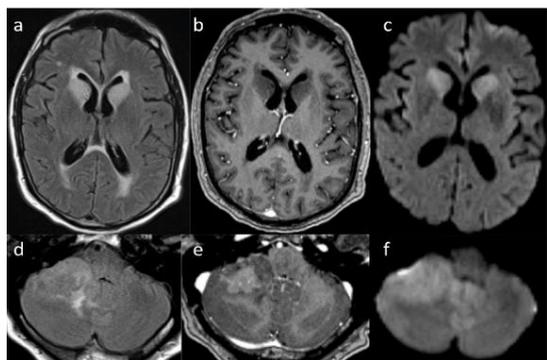

Figure 2: Brain MRI obtained 10 months later. a) Axial MRI scans depicting FLAIR b) signal change of the bilateral caudate head with transpendymal flow that does not enhance c) with gadolinium contrast but does demonstrate restricted diffusion on DWI d) Axial scans of the cerebellum demonstrate a 3.4 x 2.3cm mass e) with heterogeneous enhancement and f) restricted diffusion.

One week prior to presentation, he was diagnosed with pancreatitis and cholecystitis and underwent laparoscopic cholecystectomy with subsequent discharge to a rehabilitative hospital for further treatment. The patient's neurologic symptoms continued prompting MR imaging

that revealed a right-sided cerebellar lesion, fourth ventricular effacement, and redemonstrations of the high signal intensity of the bilateral caudate heads on FLAIR sequences (Figure 2). These findings led to referral to our center for further management recommendations. Upon our evaluation, his exam was significant only for slight right-sided dysmetria. Otherwise, routine neurologic examination was unremarkable. A CT scan of the chest abdomen and pelvis was obtained as part of a metastatic workup and found to be unremarkable for evidence of primary neoplasm.

II Operation

The patient underwent a retrosigmoid burr hole biopsy with image guidance. He was positioned semi laterally with head turned to the left. After dural opening, an image-guided biopsy needle was inserted into the cerebellar mass and multiple biopsies were obtained.

After the initial biopsy, the patient was discussed at the University of Iowa multidisciplinary neuro-oncology as to whether or not there would be any benefit of performing a more extensive resection operation of the cerebellar mass. Given the concern for metastatic tumor in the bilateral caudate nuclei and hydrocephalus, the patient subsequently underwent biopsy of the right caudate head under image guidance and ventriculoperitoneal shunt placement.

III Histopathological Examination and Post-Operative Course

Biopsies taken from the cerebellar mass showed brain parenchyma diffusely infiltrated by hypercellular sheets of medium- to large-sized monomorphic tumor cells with ovoid nuclei, speckled chromatin and synaptophysin-positivity by immunohistochemistry (Figure 3A, 3B). Rare reticulin-free pale islands of tumor surrounded by reticulin-rich desmoplastic areas were consistent with a desmoplastic/nodular medulloblastoma, WHO grade IV.

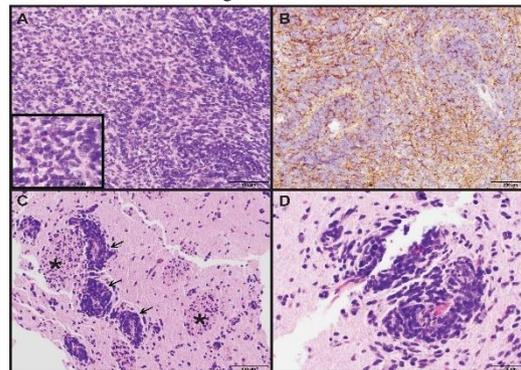

Figure 3: Photomicrographs of cerebellar and caudate biopsies. (A) Medulloblastoma from the cerebellar biopsy showing sheet-like growth with some accumulation around blood vessels. Inset showing crowded tumor cell cytology with speckled chromatin. (H&E, 200X and 400X original magnifications) (B) Synaptophysin immunostaining of same region from (A) showing diffuse tumor cell positivity (200X original magnification). (C, D) Biopsy of caudate showing aggregates of medulloblastoma tumor cells surrounding blood vessels (arrows) with infiltration into adjacent deep gray matter. White matter tracts running through the caudate, so-called "pencil fibers of Wilson", are identified (asterisk). (H&E, 200X and 400X original magnifications).

Pathology from the caudate head was similar to the cerebellar tumor with medulloblastoma tumor cells infiltrating the striated gray and white matter of the caudate with a predilection for perivascular organization (Figure 3C & 3D). This is thought to represent metastatic medulloblastoma, WHO grade IV. MRI of the spine did not reveal any apparent spinal lesions to suggest additional metastases.

The patient was evaluated by medical and radiation oncology who recommended whole cranial irradiation followed by focal irradiation to local disease as the standard treatment of craniospinal irradiation with concurrent chemotherapy to metastatic medulloblastoma was limited secondary to his age and performance status [11]. He underwent whole brain radiation therapy to 36 Gy followed by a boost to his local intracranial disease to 55.8 Gy. During his radiation treatment course, he became delirious that was suspected to be due to long term dexamethasone use, for which he was initiated on haloperidol with gradual recovery. To decrease his total number of treatments, his daily whole brain radiation dose was increased to 21.6 Gy over 12 fractions with another local boost to 45.6 Gy/20 fractions. After discussions with the patient and his family, he was discharged to home with hospice, as he did not want chemotherapy with its associated side effects.

Discussions

Medulloblastoma is uncommonly encountered in adults [12]. Its incidence peaks at age 0-4 with declining incidence in the 10-14, 20-34 and 65-74 age groups [13]. It predominantly affects males, with one series showing 8 in 10 patients were male typically no older than 40 years of age [14, 15]. Symptoms are consistent with elevations in intracranial pressure and consist of nausea, vomiting, and headache, and duration typically is less than 3 months although some report mean duration for as long as 6 months [16-18].

The WHO has described 4 histological subtypes: classic, large cell/anaplastic, desmoplastic-nodular, and medulloblastoma with extensive nodularity [1]. These subtypes have been associated with imaging characteristics on MRI with the classic type typically midline, homogenous and well circumscribed with low signal intensity on T1, minimally T2 bright, moderately bright on FLAIR and high signal restriction on DWI/ADC consistent with high cellularity [19]. Desmoplastic type is typically peripherally located in the cerebellum with avid contrast enhancement with high signal restriction; it also is associated with older age [20]. Large cell/anaplastic is the most malignant and has a more variable presentation, but typically is small with marked restricted diffusion and diffuse enhancement; leptomeningeal spread often is present [21].

More recently, molecular subtypes have been defined to provide more precise adjuvant anti-neoplastic therapy and to aid in prognosis [22]. There are 4 subtypes, 2 with defined molecular abnormalities: WNT, SHH, group 3, and group 4. WNT is associated with mutations in the CTNNB1 gene encoding Beta-catenin, a transcription factor that mediates cell-cell adhesion, and chromosome 6 deletions in more than 80% of pathologic samples [23, 24]. The WNT subtype accounts for only 10% of all cases and have the best prognosis with 5-year survival rate greater than 90% with gross total resection [23, 25]. They almost

exclusively demonstrate classic histology and typically present in older children and adolescents [23].

SHH type is associated with all histologic subtypes, with classic and desmoplastic the most frequently identified [26]. Of note, nearly all histologic desmoplastic or nodular subtypes are associated with the SHH group. Increased SHH activity is correlated with mutations in PTCH1, SMO, and SUFU and thought to be involved in upregulation of the SHH signaling cascade [11, 27-29]. 5-year survival is approximately 75% and metastatic dissemination occurs in 15-20% [30]. Consistent with the histologic anatomic localization, adults with SHH subtype are frequently observed in the cerebellar hemispheres [26, 31].

Group 3 has no identified cell signaling alteration, though nearly 1/3 demonstrate overactivation of oncogenes GFII and GFIIIB and overamplification of MYC3 was seen exclusively with group 3; isochromosome 17q may also be seen in some cases [32]. Group 3 typically is associated with classic histology though large cell is seen in as much as 40% of cases [25]. Group 3 is almost always in infants and children is metastatic in 45% of cases with 5 year survival of approximately 50%, giving it the worst prognosis among all subtypes [24, 25, 33, 34].

Group 4 is associated most frequently with classic or large cell histologic type, and in 80% of cases, isochromosome 17q occurs and a mutation in the gene KDM6A, a histone demethylase, on the X chromosome may account for the 2-3 times male predominance of this subtype [24, 30]. MYC amplification may occur in less than 10% of cases [35]. Moreover, 30% of cases are associated with a mutation in cyclin dependent kinase 6 (CDK6), which is involved in cell cycle progression and differentiation [36]. Group 4 is the most common subgroup and is found in 50% of pediatric cases and 25% of adult cases [30]. Leptomeningeal metastases are common, occurring in up to 40% of cases [35].

Guidelines regarding use of adjuvant chemotherapy are well established in pediatric literature; its benefit in adult patients remains uncertain. Chemotherapy is less well tolerated in adults and no randomized clinical trials have compared radiation therapy to radiation therapy plus chemotherapy in adults to determine the clinical benefit of adding chemotherapy. Use of adjuvant chemotherapy is generally reserved for adults with high-risk disease, although to date there has not been a consensus reached on regimens, doses, and timing of chemotherapy in pediatric or adult settings. A recent retrospective analysis of large cancer database adding chemotherapy to craniospinal irradiation (CSI) showed an overall survival benefit even in patients with M0 disease [37].

Adjuvant radiation therapy following surgery is the standard of care for managing adult patients with average risk medulloblastoma. Reduced-dose CSI (23.4 Gy in 13 fractions) plus a boost to the posterior fossa (31.8 Gy in 17 fractions) with concomitant vincristine and adjuvant lomustine, vincristine, and cisplatin is a favored approach with careful monitoring of toxicities [38]. Although this study was conducted in patients between age groups 3 and 21 years, it showed an encouraging progression-free survival (PFS) rate of 86% at 3 years and 79% at 5 years that is comparable to full dose radiation therapy alone. CSI-associated morbidity in adults is comparatively less than children; hence full dose CSI (36 Gy in 20 fractions) and a boost to a total of 54 to 55.8 Gy to the

primary brain site without chemotherapy is also a reasonable option in management of patients with average risk MB [39, 40].

Adult MB patients with high-risk disease (large cell or anaplastic medulloblastoma, supratentorial PNET, disease dissemination, unresectable tumors or residual tumors more than 1.5 cm² post-surgery) are treated with standard dose CSI and posterior fossa radiation. The adjuvant chemotherapeutic regimens widely used are cisplatin or carboplatin and etoposide with or without cyclophosphamide as per a prospective study that reported 5-year PFS rate of 69% and 5-year OS rate of 75% [41]. Chemotherapy is generally administered before CSI as it is better tolerated, because after CSI the incidence of hematological and neurological toxicity is higher. Collection of stem cells before radiation therapy could be considered for potential future autologous transplant at disease progression.

In the setting of recurrence, etoposide, temozolomide or high dose chemotherapy with autologous stem cell transplant are all viable options [42-46]. Vismodegib, a small molecule inhibitor of Smoothened (SMO) has shown promising activity in recurrent or refractory medulloblastoma with sonic hedgehog mutations that constitute 80% of adult medulloblastoma patients [47, 48]. A current trial is underway testing this therapy as front-line treatment (NCT01878617).

Metastases of medulloblastoma frequently occur by CSF dissemination, of which the most well-known are the drop metastases of the cauda equina described as "sugar coating" for their nodular appearance. Hematogenous spread is quite rare now that systemic chemotherapy has been added as the standard of care [49]. One phenomenon reported in the literature is that of primary leptomeningeal medulloblastoma first described by Ferrara et al., where there was widespread dissemination in the subarachnoid space of the posterior fossa without a true mass lesion identified [50]. Additionally, there have been reports of supratentorial spread of medulloblastoma, which has been documented to occur in the sub frontal region, cribriform plate, occipital pole, and dissemination through the ventricular system [51-55]. However, after a thorough review of the literature, our case appears to be the first reported where the MRI findings in the caudate head were more apparent than the primary mass lesion in the lateral aspect of the cerebellum on initial imaging.

Conclusions

This unique report demonstrates that medulloblastoma can present with extensive supratentorial disease in the absence of an apparent mass in the posterior fossa. Medulloblastoma should be considered on the differential diagnosis for diffuse supratentorial lesions and should prompt in-depth examination of the posterior fossa.

Highlights

- Medulloblastoma can have supratentorial dissemination in the absence of overt cerebellar disease.
- Medulloblastoma metastatic disease can appear with high FLAIR signal without significant contrast enhancement.
- Lesions suspicious for supratentorial metastatic disease especially adjacent to the ependymal space should prompt detailed inspection

of the posterior fossa when a primary oncologic source is not identified.

- Medulloblastoma has 4 histological subtypes and 4 molecular subtypes.
- Adjuvant chemotherapy may be considered to post-surgical craniospinal radiation.

Abbreviations

- MB:** Medulloblastoma
CSI: Craniospinal Irradiation
CSF: Cerebrospinal Fluid
PNET: Primitive neuroectodermal tumor
PFS: Progression-free survival
OS: overall survival
WHO: World Health Organization
FLAIR: Fluid attenuated Inversion Recovery
CT: Computed Tomography
MRI: Magnetic Resonance Imaging
Gy: Gray
DWI/ADC: Diffusion weighted image, Apparent Diffusion Coefficient
WNT: wnt signaling pathway
SHH: Sonic Hedgehog
CTNNB1: Catenin-Beta-1
PTCH1: Protein patched homolog 1 gene
SMO: smoothened protein gene
SUFU: suppressor of fused homolog protein gene
GFI1: Growth factor independent 1
GFI1B: Growth factor independent 1B
MYC3: Myelocytomatosis oncogene cellular homolog 3
CDK6: Cyclin dependent kinase 6

REFERENCES

1. DN Louis, A Perry, G Reifenberger, A von Deimling, D Figarella-Branger et al. (2016) The 2016 World Health Organization Classification of Tumors of the Central. *Acta Neuropathol* 131: 803-820. [[Crossref](#)]
2. A Barkovich, C Raybaud (2011) Pediatric Neuroimaging, 5th ed., LWW, Philadelphia, PA.
3. L Amador, Charles C Thomas (1983) Brain Tumors in the Young. *Springfield*.
4. L Rubenstein (1972) Tumors of the Central Nervous System: Atlas of Tumor Pathology, Armed Forces Institute of Pathology, Washington, D.C.
5. D Russell, L Rubenstein (1989) Pathology of Tumors of the Nervous System, Williams & Wilkins, Baltimore.
6. R Roberts, CF Lynch, MP Jones, MN Hart (1991) Medulloblastoma: a population-based study of 532 cases. *J Neuropathol Exp Neurol* 50: 134-144. [[Crossref](#)]
7. A Maleci, L Cervoni, R Delfini (1992) Medulloblastoma in children and in adults: a comparative study. *Acta Neurochir (Wien)* 119: 1-4. [[Crossref](#)]
8. J Farwell, J Flannery (1987) Adult occurrence of medulloblastoma. *Acta Neurochir* 86: 1-5.

9. S Meyers, S Wildenhain, J Chang, E Bourekas, P Beattie et al. (2000) Postoperative evaluation for disseminated medulloblastoma involving the spine. *AJNR Am J Neuroradiol* 21: 1757-1765. [[Crossref](#)]
10. K Koeller, EJ Rushing (2003) From the archives of the AFIP: medulloblastoma: a comprehensive review with radiologic-pathologic correlation. *Radiographics* 23: 1613-1637. [[Crossref](#)]
11. M Kool, DT Jones, N Jager, PA Northcott, TJ Pugh et al. (2014) Genome sequencing of SHH medulloblastoma predicts genotype-related response to smoothed inhibition. *Cancer Cell* 25: 393-405. [[Crossref](#)]
12. Q Ostrom, H Gittleman, J Fulop, M Liu, R Blanda et al. (2015) CBTRUS Statistical Report: Primary Brain and Central Nervous System Tumors. *Neuro Oncol* 17: iv1-iv62. [[Crossref](#)]
13. C.E Team (2000) Central Brain Tumor Registry of the United States - Statistical Report 1992-1997, years data collected., CBTRUS, Chicago.
14. M Giordana, P Schiffer, M Lanotte, P Girardi, A Chio (1999) Epidemiology of adult medulloblastoma. *Int J Cancer* 80: 689-692. [[Crossref](#)]
15. K Peterson, R Walker (1995) Medulloblastoma/primitive neuroectodermal tumor in 45 adults. *Neurology* 45: 440-442. [[Crossref](#)]
16. TS Park, HJ Hoffman, EB Hendrick, RP Humphreys, LE Becker (1983) Medulloblastoma: clinical presentation and management. Experience at the hospital for sick children, toronto, 1950-1980. *J Neurosurg* 58: 543-552. [[Crossref](#)]
17. LN Sutton, PC Phillips, PT Molloy (1996) Surgical management of medulloblastoma. *J Neurooncol* 29: 9-21. [[Crossref](#)]
18. S Gaur, S Kumar, P Balasubramaniam (2015) An analysis of medulloblastoma: 10 year experience of a referral institution. *Indian J Cancer* 52: 575-578.
19. KW Yeom, BC Mobley, RM Lober, JB Andre, S Partap et al. (2013) Distinctive MRI features of pediatric medulloblastoma subtypes. *AJR Am J Roentgenol* 200: 895-903. [[Crossref](#)]
20. A Poretti, A Meoded, T Huisman (2012) Neuroimaging of pediatric posterior fossa tumors. *J Magn Reson Imaging* 35: 32-47. [[Crossref](#)]
21. C Raybaud, V Ramaswamy, M Taylor, S Laughlin (2015) Posterior fossa tumors in children: developmental anatomy and diagnostic imaging. *Childs Nerv Syst* 31: 1661-1676. [[Crossref](#)]
22. MD Taylor, PA Northcott, A Korshunov, M Remke, YJ Cho et al. (2012) Molecular subgroups of medulloblastoma: the current consensus. *Acta Neuropathol* 123: 465-472. [[Crossref](#)]
23. PA Northcott, DJ Shih, J Peacock, L Garzia, A Morrissy et al. (2012) Subgroup-specific structural variation across 1,000 medulloblastoma genomes. *Nature* 488: 49-56. [[Crossref](#)]
24. D Shih, P Northcott, M Remke, A Korshunov, V Ramaswamy et al. (2014) Cytogenetic prognostication within medulloblastoma subgroups. *J Clin Oncol* 32: 886-896. [[Crossref](#)]
25. M Kool, A Korshunov, M Remke, D Jones, M Schlanstein et al. (2012) Molecular subgroups of medulloblastoma: an international meta-analysis. *Acta Neuropathol* 123: 473-484. [[Crossref](#)]
26. P Northcott, T Hielscher, A Dubuc, S Mack, D Shih et al. (2011) Pediatric and adult sonic hedgehog medulloblastomas are clinically. *Acta Neuropathol* 122: 231-240. [[Crossref](#)]
27. G Zhu, S Rankin, J Larson, X Zhu, L Chow et al. (2016) PTEN signaling in the postnatal perivascular progenitor niche drives Medulloblastoma Formation. *Cancer Res* 77: 123-133. [[Crossref](#)]
28. L Hoch, H Faure, H Roudaut, A Schoenfelder, A Mann et al. (2015) MRT-92 inhibits Hedgehog signaling by blocking overlapping binding sites. *FASEB J* 29: 1817-1829. [[Crossref](#)]
29. M Raducu, E Fung, S Serres, P Infante, A Barberis et al. (2016) SCF (Fbx17) ubiquitylation of Sufu regulates Hedgehog signaling. *Embo J* 35: 1400-1416. [[Crossref](#)]
30. A Gajjar, G Robinson (2014) Medulloblastoma-translating discoveries from the bench to the bedside. *Nat Rev Clin Oncol* 11: 714-722. [[Crossref](#)]
31. A Wefers, M Warmuth-Metz, J Poschl, A von Bueren, C Monoranu et al. (2014) Subgroup-specific localization of human medulloblastoma based on pre-operative. *Acta Neuropathol* 127: 931-933. [[Crossref](#)]
32. P Northcott, C Lee, T Zichner, A Stutz, S Erkek et al. (2014) Enhancer hijacking activates GFII family oncogenes in medulloblastoma. *Nature* 511: 428-434. [[Crossref](#)]
33. P Northcott, D Jones, M Kool, G Robinson, R Gilbertson et al. (2012) Medulloblastomics: the end of the beginning. *Nat Rev Cancer* 12: 818-834. [[Crossref](#)]
34. A Gajjar, S Pfister, M Taylor, R Gilbertson (2014) Molecular insights into pediatric brain tumors have the potential to transform. *Clin Cancer Res* 20: 5630-5640. [[Crossref](#)]
35. D Coluccia, C Figueredo, S Isik, C Smith, J Rutka (2016) Medulloblastoma: Tumor Biology and Relevance to Treatment and Prognosis Paradigm. *Curr Neurol Neurosci Rep* 16: 43. [[Crossref](#)]
36. F Mendrzyk, B Radlwimmer, S Joos, F Kokocinski, A Benner et al. (2005) Genomic and Protein Expression Profiling Identifies CDK6 As Novel Independent Prognostic Marker in Medulloblastoma. *J Clin Oncol* 23: 8853-8862. [[Crossref](#)]
37. BH Kann, NH Lester-Coll, HS Park, DN Yebova, JR Kelly et al. (2016) Adjuvant chemotherapy and overall survival in adult medulloblastoma. *Neuro Oncol* 19: 259-269. [[Crossref](#)]
38. RJ Packer, A Gajjar, G Vezina, L Rorke-Adams, PC Burger, PL Robertson et al. (2006) Phase III study of craniospinal radiation therapy followed by adjuvant chemotherapy for newly diagnosed average-risk medulloblastoma. *J Clin Oncol* 24: 4202-4208. [[Crossref](#)]
39. C Chargari, L Feuvret, A Levy, I Lamprogrou, A Assouline et al. (2010) Reappraisal of clinical outcome in adult medulloblastomas with emphasis on patterns of relapse. *Br J Neurosurg* 24: 460-467. [[Crossref](#)]
40. AW Chan, NJ Tarbell, PM Black, DN Louis, MP Frosch et al. (2000) Adult medulloblastoma: prognostic factors and patterns of relapse. *Neurosurgery* 47: 623-631. [[Crossref](#)]
41. AA Brandes, M Ermani, P Amista, U Basso, F Vastola et al. (2003) The treatment of adults with medulloblastoma: a prospective study. *Int J Radiat Oncol Biol Phys* 57: 755-761. [[Crossref](#)]
42. DM Ashley, L Meier, T Kerby, FM Zalduondo, HS Friedman et al. (1996) Response of recurrent medulloblastoma to low-dose oral etoposide. *J Clin Oncol* 14: 1922-1927. [[Crossref](#)]
43. MC Chamberlain, PA Kormanik (1997) Chronic oral VP-16 for recurrent medulloblastoma. *Pediatr Neurol* 17: 230-234. [[Crossref](#)]
44. HS Nicholson, CS Kretschmar, M Krailo, M Bernstein, R Kadota et al. (2007) Phase 2 study of temozolomide in children and adolescents with recurrent central nervous system tumors: a report from the Children's Oncology Group. *Cancer* 110: 1542-1550. [[Crossref](#)]
45. IJ Dunkel, SL Gardner, JH Garvin Jr, S Goldman, W Shi et al. (2010) High-dose carboplatin, thiopeta, and etoposide with autologous stem

- cell rescue for patients with previously irradiated recurrent medulloblastoma. *Neuro Oncol* 12: 297-303. [[Crossref](#)]
46. P Gill, M Litzow, J Buckner, C Arndt, T Moynihan et al. (2008) High-dose chemotherapy with autologous stem cell transplantation in adults with recurrent embryonal tumors of the central nervous system. *Cancer* 112: 1805-1811. [[Crossref](#)]
47. GW Robinson, BA Orr, G Wu, S Gururangan, T Lin et al. (2015) Vismodegib Exerts Targeted Efficacy Against Recurrent Sonic Hedgehog-Subgroup Medulloblastoma: Results From Phase II Pediatric Brain Tumor Consortium Studies PBTC-025B and PBTC-032. *J Clin Oncol* 33: 2646-2654. [[Crossref](#)]
48. A Gajjar, CF Stewart, DW Ellison, S Kaste, LE Kun et al. (2013) Phase I study of vismodegib in children with recurrent or refractory medulloblastoma: a pediatric brain tumor consortium study. *Clin Cancer Res* 19: 6305-6312. [[Crossref](#)]
49. N Tarbell, J Loeffler, B Silver, E Lynch, B Lavally et al. (1991) The change in patterns of relapse in medulloblastoma. *Cancer* 68: 1600-1604. [[Crossref](#)]
50. M Ferrara, L Bizzozero, E Fiumara, V D' Angelo, C Corona et al. (1989) leptomeningeal dissemination of medulloblastoma. Report of an unusual. *J Neurosurg Sci* 33: 219-223. [[Crossref](#)]
51. C Arseni, A Constantinescu, L Danaïla (1976) Supratentorial dissemination of medulloblastomas. *Schweiz Arch Neurol Neurochir Psychiatr* 119: 299-306. [[Crossref](#)]
52. E Garcia, G Diaz, T Soto, H Simon, B Mateos et al. (1993) Cerebellar medulloblastoma in childhood: supratentorial metastasis. *Neurologia* 8: 131-134. [[Crossref](#)]
53. J Gliemroth, U Kehler, U Knopp, E Reusche, G Nowak (1998) A multifocal cerebellar and supratentorial medulloblastoma in an adult. *Acta Neurochir (Wien)* 140: 723-724. [[Crossref](#)]
54. B Jereb, N Sundaresan, B Horten, A Reid, J Galicich (1981) Supratentorial recurrences in medulloblastoma. *Cancer* 47: 806-809.
55. S Kumar, A Handa, D Jha, A Choudhary (2016) Supratentorial metastasis of medulloblastoma in adults. *Asian J Neurosurg* 11: 320. [[Crossref](#)]