

Available online at www.sciencerepository.org

Science Repository



Case Report and Review of the Literature

The Development of Acquired Amegakaryocytic Thrombocytopenia in a Patient with Idiopathic Thrombocytopenic Purpura

Yoshiki Uemura^{1*}, Daizo Sawamura² and Mitsuo Okada³

¹Department of Hematology, Chikamori Hospital, Okawasuji, Kochi-shi, Kochi-ken, Japan ²Department of Nephrology, Chikamori Hospital, Okawasuji, Kochi-shi, Kochi-ken, Japan ³Department of Gastroenterology, Chikamori Hospital, Okawasuji, Kochi-shi, Kochi-ken, Japan

ARTICLEINFO

Article history: Received: 12 July, 2023 Accepted: 1 August, 2023 Published: 15 August, 2023 Keywords: Amputation eltrombopag Helicobacter pylori thrombocytopenia

ABSTRACT

A 67-year-old Japanese male patient with *Helicobacter pylori* infection developed severe thrombocytopenia and was diagnosed with primary immune thrombocytopenia (ITP) on December 22, 2021. He was treated with *Helicobacter pylori* eradication therapy, corticosteroids, and eltrombopag (ELT). The platelet count (PLT) improved rapidly; however, after ELT cancellation and corticosteroid reduction, the PLT swiftly decreased. When the corticosteroid dose was increased, the PLT rapidly increased. The corticosteroid dose was reduced immediately; however, the patient presented with subacute arterial obstruction in the right leg and ultimately underwent surgical thrombectomy and transmetatarsal amputation. After corticosteroid cancellation, the PLT again decreased swiftly. Corticosteroids and ELT were thus re-administered. The PLT showed a tendency to recover temporarily, although the drug reaction was not gradual and showed a tendency to decrease. After a repeated BM aspiration, only megakaryocytes were not detected. We determined that the pathogenesis of the severe thrombocytopenia converted from ITP to acquired amegakaryocytic thrombocytopenia (AAMT). Cases of a conversion from ITP to AAMT are extremely rare, and the mechanism underlying this conversion is not well understood. Herein, we report the first case, to the best of our knowledge, in which transmetatarsal amputation triggered the progression of ITP to AAMT.

© 2023 Yoshiki Uemura. Hosting by Science Repository.

Introduction

Acquired amegakaryocytic thrombocytopenia (AAMT) is a rare hematological disorder characterized by reduced or absent megakaryocytes (Mgks) in the bone marrow (BM). It is speculated that the incidence of AAMT is higher than the case numbers generally recognized because it is frequently misdiagnosed as immune thrombocytopenia (ITP) [1]. However, it is extremely rare that the pathogenesis of thrombocytopenia converts from ITP to AAMT; only three reports, to the best of our knowledge, have shown this [2-4].

In this case study, we present a fourth patient who converted from ITP to AAMT. The first patient in the literature was treated with a combination of plasmapheresis and vinblastine infusion. This combination therapy promptly resulted in a rise in the platelet count (PLT). However, the effective treatment period was relatively short. The

second patient had ITP with hepatitis C. When this patient died of liver failure, autopsy showed that it was AAMT, not ITP [3]. The third patient was diagnosed with ITP. Splenectomy was performed because of prednisolone (PSL) resistance. The PLT rapidly increased but decreased again. The BM examination revealed a conversion to AAMT. The patient then periodically repeated AAMT [4]. In our patient, ITP became refractory after amputation of the right metatarsal, and then converted to AAMT. Three mechanisms have been suggested to explain the onset of AAMT: i) maturational restraint of Mgks by external factors, such as hepatitis C and cytomegalovirus infection; ii) maturational restraint of Mgks by endogenous stimulation or T cell-related autoimmunity; and iii) initial symptoms of stem cell abnormalities. No external factors or stem cell abnormalities were observed in this case.

The AAMT in our patient appeared to develop due to endogenous stimulation or T cell-related autoimmunity. The autoantibody against glycoprotein (GP)IIb/IIIa is the most influential factor in platelet

^{*}Correspondence to: Yoshiki Uemura, Chikamori Hospital, 1-1-16, Okawasuji, Kochi-shi, 780-8522 Kochi-ken, Japan; Tel: +81888225231; Fax: +8188-8717264; E-mail: khs1040@chikamori.com

^{© 2023} Yoshiki Uemura. This is an open-access article distributed under the terms of the Creative Commons Attribution License, which permits unrestricted use, distribution, and reproduction in any medium, provided the original author and source are credited. Hosting by Science Repository. http://dx.doi.org/10.31487/j.JCMCR.2023.01.01

destruction in ITP [5, 6]. In contrast, the ultrafine morphology of Mgksampuin patients with ITP demonstrates characteristics of apoptosis, such asHere,mitochondrial swelling, autophagic vacuolization, and chromatinaggregation [7]. This suggests that ITP involves not only the peripheraldestruction of platelets, but also a platelet-producing obstacle. Anti-Casethrombopoietin (TPO) receptor (c-MPL) antibodies inhibit the bindingA

of the ligand to c-MPLs on stem cells and Mgks, resulting in the inhibition of the TPO signal. The anti-c-MPL antibody is thought to be a functional autoantibody that induces AAMT [8]. Thus, thrombocytopenia in ITP or systemic lupus erythematosus (SLE) is thought to be caused simultaneously by the destruction of platelets and restraint of Mgk maturation, which are individually mediated by two types of autoantibodies [9].

However, patients with ITP usually do not have sufficient anti-c-MPL antibody titers to induce AAMT [10]. Among the three case reports in which ITP converted to AAMT, one showed that hepatitis C might be the main factor in the conversion. However, the others did not have any meaningful factors. We encountered a rare case of transmetatarsal

 Table 1: Blood test. At onset of ITP (December 23, 2023).

amputation for extensive toe necrosis that converted from ITP to AAMT. Here, we report this case along with a literature review.

Case Presentation

A 67-year-old male patient was hospitalized with severe thrombocytopenia (Table 1). He was diagnosed with *Helicobacter pylori*-associated ITP based on an increase in the number of Mgks in the BM (Figure 1A), high serum anti-*Helicobacter pylori* immunoglobulin (Ig) G antibody titers, and the presence of atrophic gastritis. The PLT rapidly recovered after treatment with *Helicobacter pylori* eradication therapy and PSL. The PLT then completely recovered, even after tapering the PSL dose using eltrombopag (ELT). After canceling the treatment with *Helicobacter pylori* was not detected; however, the BM image was compatible with ITP. After increasing the PLT was observed. The patient presented with right toe necrosis due to arterial thrombosis of the lower extremity and underwent amputation of the right metatarsal bone.

Complete Blood Count		Biochemis	stry test	Serological test	Serological test		Bone marrow	
WBC	3,100/µ <i>l</i>	TP	7.4 g/d <i>l</i>	ANA	<40	NCC	$26.1 imes 10^4 / \mu l$	
Segmented neutrophil	63.0%	Alb	4.4 g/d <i>l</i>	aCL-β2GP1	≦1.2	MgK	135/µ <i>l</i>	
lymphocyte	26.0%	AST	52 U/l	aCL	≦8	Pro.E	0.2%	
Monocyte	9.5%	ALT	60 U/l	LA dRVVT	≦1.2	Ba.E	4.2%	
Basophilic	1.0%	ALP	358 IU/ml	anti HP IgG Ab	25 U/m <i>l</i>	Poly.E	22.0%	
Atypical lymphocyte	0.5%	γ-GTP	113 IU/ <i>l</i>	HCV Ab	(-)	Orth.E	0.8%	
RBC	$426\times 10^4\!/\mu l$	LDH	250 U/l	HBs Ag	(-)	M.Bla	1.2%	
Hb	13.6 g/dl	T-bil	1.4 mg/d <i>l</i>	IgG	857 mg/d <i>l</i>	Pro	3.2%	
Ht	39.2%	D-bil	0.5 mg/dl	IgA	118 mg/d <i>l</i>	Myelo	13.2%	
MCV	92.0 f <i>l</i>	BUN	4.7 mg/dl	IgM	780 mg/d <i>l</i>	Meta	5.2%	
Plt	$1.0 imes 10^4/\mu l$	Cr	0.75 mg/dl	FLC κ/λ ratio	8.59	Stab	9.8%	
		UA	3.6 mg/dl	PAIgG	2190 ng/107 cells	Seg	23.4%	
Urinalysis		T-CHO	192 mg/d <i>l</i>			Eo	2.8%	
Color	yellow	TG	69 mg/d <i>l</i>	Coagulation		Ba	0.2%	
Protein	(±)	glu	100 mg/dl	PT-INR	1.03	Ly	10.4%	
Glucose	(-)	HbA1c	5.3%	APTT	29.5	Mo	2.4%	
Occult blood	1(+)	Na	142 mEq/l	Fibrinogen	525.8	Plasma	0.8%	
		K	3.5 mEq/l	FDP	≦2.5	МΦ	0.2%	
		Cl	108 mEq/l	D-dimer	0.7 ng/ml	M/E	2.3%	
		CRP	2.01 mg/dl			chromos	ome 46 X, Y	

Once treatment with PSL and ELT was discontinued, the PLT swiftly decreased again. After readministering PSL and ELT, a rise in the PLT was soon observed, although the PLT remained approximately $1.5 \times 10^4/\mu$ L and gradually decreased. The patient became resistant to ELT and PSL and required frequent platelet transfusions. In addition, because of the progression of anemia due to the bleeding tendency, the patient occasionally required red blood cell transfusions. There is a report that tirabrutinib, a newly developed Bruton's tyrosine kinase inhibitor approved for waldenstrom macroglobulinemia (WM), lymphoplasmacytic lymphoma, and primary central nervous system lymphoma in Japan, is effective for refractory ITP with IgM-monoclonal gammopathy of undetermined significance (MGUS) [9]. However,

recovery of the PLT with tirabrutinib treatment was not observed in our case (Figure 2A).

Reexamination of the BM barely detected Mgks (Figure 1B). Consequently, the patient was diagnosed with AAMT (Table 2). We initiated the patient on immunosuppressive therapy using human/rabbit anti-thymocyte immunoglobulin (ATG), cyclosporine, and methyl-PSL together with romiplostim. Because the counts of white blood cells and reticulocytes decreased rapidly after immunosuppressive therapy was initiated, the patient received lenograstim daily and frequent red blood cell transfusions. BM examination did not detect any Mgks (Figure 1C). We detected an improvement in pancytopenia two months after the initiation of immunosuppressive therapy (Figure 2B).

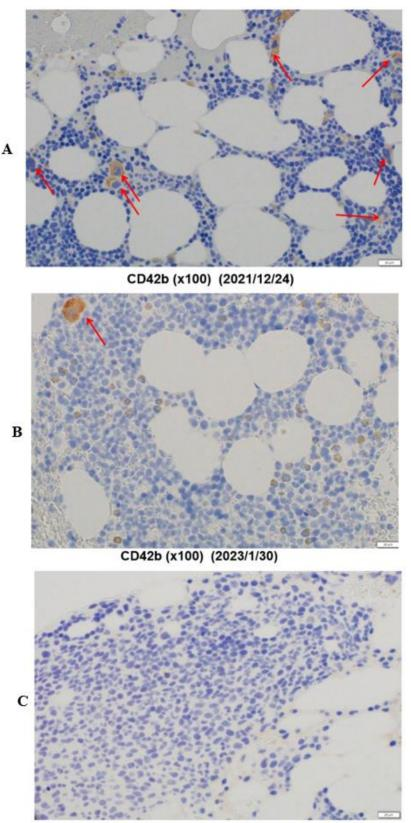

CD42b (x100) (2023/3/8)

Figure 1: Image of bone marrow. CD42b staining (×100). Red arrows point to megakaryocytes. **A)** At onset of ITP (December 24, 2023). **B)** When all treatments for ITP have failed (January 30, 2023). **C)** Five weeks after starting immunosuppressive therapy (March 8, 2023).

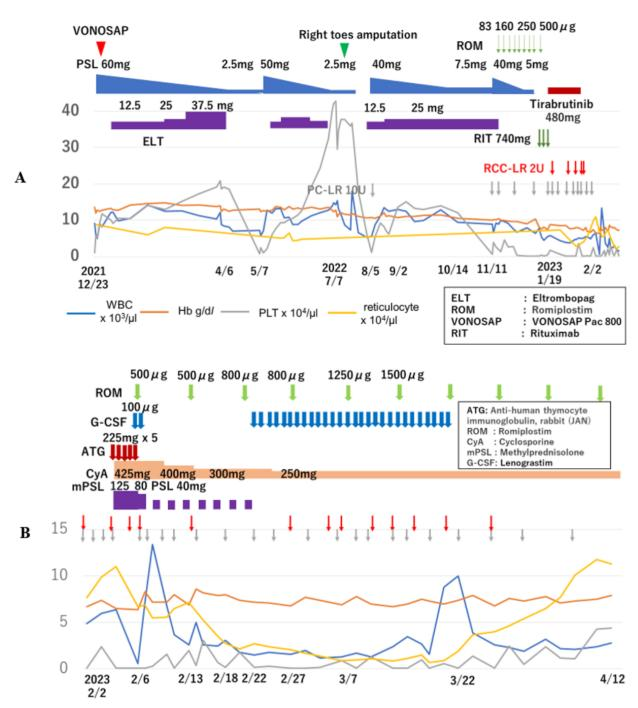

Figure 2: Clinical course. A) Clinical course until ITP becomes refractory. B) Clinical after immunosuppressive therapy.

Complete Blood Count		Biochemistry test		Bone marrow	
WBC	4,800/µ <i>l</i>	Alb	3.8 g/d <i>l</i>	NCC	$30.0\times 10^4/\mu l$
Segmented neutrophil	49.8%	AST	16 U/ <i>l</i>	MgK	<15 /µl
lymphocyte	19.6%	ALT	9 U/l	Pro.E	0.2%
Monocyte	17.3%	ALP	72 IU/m <i>l</i>	Ba.E	3.0%
Basophilic	1.0%	γ-GTP	24 IU/l	Poly.E	14.8%
Atypical lymphocyte	0.5%	LDH	251 U/l	Orth.E	0.6%
RBC	226 x 10 ⁴ /µl	T-bil	2.1 mg/dl	M.Bla	2.2%

Table 2: Blood test. When all treatments for ITP have failed (January 30, 2023).

Hb	6.7 g/dl	BUN	9.4 mg/d <i>l</i>	Pro	3.0%
Ht	21.5%	Cr	0.87 mg/dl	Myelo	11.2%
MCV	95.1 f <i>l</i>	UA	3.3 mg/dl	Meta	11.8%
Plt	${<}0.1 imes10^4\!/\!\mu l$	glu	98 mg/d <i>l</i>	Stab	15.6%
reticulocyte	$7.684 imes 10^4/\mu l$	HbA1c	5.4%	Seg	18.6%
Urinalysis		Na	146 mEq/l	Eo	6.0%
Color	yellow	K	3.4 mEq/l	Ba	0.0%
Protein	(±)	Cl	114 mEq/l	Ly	7.2%
Glucose	(-)	CRP	0.37 mg/dl	Мо	4.8%
Occult blood	1(+)			Plasma	0.6%
		Serological test		МΦ	0.0%
		TPO	26.1	M/E	3.68
				chromosome 46 X, Y	

Discussion

Four mechanisms have been suggested for the onset of AAMT. The first is the maturational restraint of Mgks by external factors, such as viral infections, toxin exposure, nutritional deficiencies, drug ingestion, alcohol excess, and previous radiotherapy of the BM [11-14]. The second is suppression of Mgk maturation by endogenous stimuli due to antibody-mediated or T-cell autoimmunity, such as thymoma, with a more aggressive disease course; adult-onset still disease; eosinophilic fasciitis; SLE; systemic sclerosis; Graves' disease; and hyperestrogenic states [12, 15-17]. The third is an early manifestation of a stem cell abnormality, such as a precursor to acute myeloid leukemia, myelodysplastic syndrome, aplastic anemia, or non-Hodgkin's lymphoma [18, 19]. The fourth is the replacement of normal marrow constituents with infiltrative or malignant processes.

Because our patient had ITP as an underlying disease, antibodymediated endogenous stimulation was considered the cause for the onset of AAMT. However, there are few reports of cases where a conversion to AAMT occurred through the progression of ITP. To the best of our knowledge, only three such studies have been published to date. The first patient converted to AAMT without a specific cause during an episode of ITP care [2]. The second patient was diagnosed with hepatitis Cmediated ITP [3]. When this patient died of liver failure, he was diagnosed with AAMT by autopsy. It was hypothesized that hepatitis C was the cause of AAMT onset. The third patient with ITP had a temporary recovery of PLT after splenectomy, but was then converted into AAMT and periodically repeated it.

Our patient with ITP underwent metatarsal bone amputation for toe necrosis caused by a lower-limb artery clot. Subsequently, he converted to AAMT. There have been no reports, to the best of our knowledge, that thrombosis, necrosis, and bone amputation were causes for AAMT onset, although we cannot exclude the possibility that these resulted in an external factor and endogenous stimulation leading to the onset of AAMT.

Two types of autoantibodies act on thrombocytopenia, based on autoimmune diseases such as ITP and SLE. If GPIIb/IIIa on the platelet surface become the target, the platelet destruction in the reticuloendothelial system predominates [5, 6]. If c-MPL on the surface of Mgks is targeted, platelet production failure predominates. c-MPL is

present on the surfaces of Mgks and hematopoietic stem cells. Anti-c-MPL antibodies inhibit the maturation and production of Mgks [9]. In thrombocytopenia with autoimmune disease, platelet destruction, which targets GPIIb/IIIa, is the main constituent. It is speculated that the production of sthenia of the anti-c-MPL antibody following some kind of stimulation participates in a conversion to AAMT. Measurement of the anti-c-MPL antibody titer is useful for the differential diagnosis of AAMT and ITP. However, they cannot be regularly inspected. The blood TPO level markedly increases in patients with AAMT, as well as aplastic anemia. In contrast, the blood TPO level in patients with ITP is only slightly higher than that in healthy individuals, despite a significant decrease in the PLT [20]. Blood TPO levels are not high in ITP because abundant Mgks adsorb the majority of the TPO. This is consistent with the finding of a past report.

AAMT does not usually respond to standard therapies, such as corticosteroid use and intravenous Ig infusion. Our patient was resistant to the steroids, eltrombopag, romiplostim, and rituximab. Tirabrutinib is a molecular-targeted drug effective against WM. As our patient did not show BM infiltration of lymphoplasmacytes and did not have an *MYD88* genetic mutation, he was diagnosed with IgM MGUS. Patel *et al.* confirmed the presence of platelet-associated (PA) IgM in patients with WM [21]. The authors reported that IgM causes thrombocytopenia. IgM antibodies form immune complexes or attach to platelet-bound IgG in a manner analogous to that of rheumatoid factors. PA IgM has also been observed in some patients with ITP with or without coexisting PA IgG [22]. Tirabrutinib has been reported to be effective for refractory ITP with IgM-MGUS [10]. However, this treatment was ineffective in the present case. A BM smear showed that the cause of thrombocytopenia had converted from ITP at that time.

After diagnosis, AAMT develops into aplastic anemia within an average of one month to two years. Patients with aplastic anemia have a poor prognosis [23]. Therefore, once AAMT is diagnosed, treatment should be initiated immediately. Our patient showed a decreasing tendency in the counts of white blood cells and reticulocytes from an early stage of immunosuppressive therapy, suggesting progression to aplastic anemia. Hoffman recommended plasmapheresis and therapy using cyclophosphamide, cyclosporine, and PSL for antibody-mediated AAMT and treatment using cyclosporine, cytokines, and ATG for Tcell-mediated AAMT [11]. Although the participation of the anti-c-MPL antibody was suggested as a mechanism of the conversion from ITP to AAMT, the administration of rituximab and PSL, which inhibit antibody production, was not effective in our patient. These findings suggest that the main pathological constituent of AAMT in our patient may have been T-cell-mediated autoimmunity. As expected, a tendency to recover from pancytopenia was observed approximately two months after the initiation of immunosuppressive therapy in our patient, including that using ATG, and the patient ultimately did not need blood transfusion.

To date, only three cases of AAMT in ITP have been reported to our knowledge. The participation of hepatitis C in the progression of AAMT was suggested in one patient. In contrast, direct induction was not observed in the other two patients. Our patient was the fourth patient and converted to AAMT after metatarsal bone amputation. Accumulation of such cases is needed in the future to clarify the cause and mechanism of the conversion from ITP to AAMT. In addition, when ITP becomes intractable during standard treatment, we should question a conversion to AAMT and BM reexamination should be conducted.

Data Availability

All data are available in the hospital's medical records.

Conflicts of Interest

Submitting authors are responsible for coauthors declaring their interests.

Funding

None.

Acknowledgements

We thank Editage (Link) for English language editing.

REFERENCES

- Agarwal N, Spahr JE, Werner TL, Newton DL, Rodgers GM (2006) Acquired amegakaryocytic thrombocytopenic purpura. *Am J Hematol* 81: 132-135. [Crossref]
- Hoffman R, Zaknoen S, Yang HH, Bruno E, LoBuglio AF et al. (1985) An antibody cytotoxic to megakaryocyte progenitor cells in a patient with immune thrombocytopenic purpura. *N Engl J Med* 312: 1170-1174. [Crossref]
- Ichimata S, Kobayashi M, Honda K, Shibata S, Matsumoto A et al. (2017) Acquired amegakaryocytic thrombocytopenia previously diagnosed as idiopathic thrombocytopenic purpura in a patient with hepatitis C virus infection. *World J Gastroenterol* 23: 6540-6545. [Crossref]
- Telek B, Kiss A, Pecze K, Ujhelyi P, Rák K (1990) A case of successfully treated cyclic amegakaryocytic thrombocytopenic purpura. *Orv Hetil* 131: 1085-1087. [Crossref]
- McMillan R, Tani P, Millard F, Berchtold P, L Renshaw et al. (1987) Platelet-associated and plasma anti-glycoprotein autoantibodies in chronic ITP. *Blood* 70: 1040-1045. [Crossref]

- Tomiyama Y, Kosugi S (2005) Autoantigenic epitopes on platelet glycoproteins. *Int J Hematol* 81: 100-105. [Crossref]
- Houwerzijl EJ, Blom NR, van der Want JJL, Esselink MT, Koornstra JK et al. (2004) Ultrastructural study shows morphologic features of apoptosis and para-apoptosis in megakaryocytes from patients with idiopathic thrombocytopenic purpura. *Blood* 103: 500-506. [Crossref]
- Kuwana M, Okazaki Y, Kajihara M, Kaburaki J, Miyazaki H et al. (2002) Autoantibody to c-Mpl (thrombopoietin receptor) in systemic lupus erythematosus: relationship to thrombocytopenia with megakaryocytic hypoplasia. *Arthritis Rheum* 46: 2148-2159. [Crossref]
- Kuwana M, Kaburaki J, Okazaki Y, Miyazaki H, Ikeda Y (2006) Two types of autoantibody-mediated thrombocytopenia in patients with systemic lupus erythematosus. *Rheumatology (Oxford)* 45: 851-854. [Crossref]
- Naka R, Kaneko H, Nagata O, Tada K, Tashima M et al. (2022) Refractory immune thrombocytopenic purpura associated with IgM monoclonal gammopathy of undetermined significance: Successful treatment with tirabrutinib plus conventional therapies. *EJHaem* 3: 513-516. [Crossref]
- Hoffman R, Bruno E, Elwell J, Mazur E, Gewirtz AM et al. (1982) Acquired amegakaryocytic thrombocytopenic purpura: a syndrome of diverse etiologies. *Blood* 60: 1173-1178. [Crossref]
- Bayer W, Sherman FE, Michaels RH, Szeto IL, Lewis JH (1965) Purpura in congenital and acquired rubella. *N Engl J Med* 273: 1362-1366. [Crossref]
- Ghos K, Sarode R, Varma N, Varma S, Garewal G (1988) Amegakaryocytic thrombocytopenia of nutritional vitamin B12 deficiency. *Trop Geogr Med* 40: 158-160. [Crossref]
- Gewirtz AM, Hoffman R (1986) Transitory hypomegakaryocytic thrombocytopenia: aetiological association with ethanol abuse and implications regarding regulation of human megakaryocytopoiesis. *Br J Haematol* 62: 333-344. [Crossref]
- Griner PF, Hoyer LW (1970) Amegakaryocytic thrombocytopenia in systemic lupus erythematosus. *Arch Intern Med* 125: 328-332. [Crossref]
- Sundström C, Lundberg D, Werner I (1972) A case of thymoma in association with megakaryocytopenia. *Acta Pathol Microbiol Scand A* 80: 487-490. [Crossref]
- Lu D, Chen Y, Ding R (1999) Study on the pathogenesis of acquired pure amegakaryocytic thrombocytopenic purpura. *Zhonghua Xue Ye Xue Za Zhi* 20: 124-126. [Crossref]
- Benedetti F, de Sabata D, Perona G (1994) T suppressor activated lymphocytes (CD8⁺/DR⁺) inhibit megakaryocyte progenitor cell differentiation in a case of acquired amegakaryocytic thrombocytopenic purpura. *Stem Cells* 12: 205-213. [Crossref]
- Lonial S, Bilodeau PA, Langston AA, Lewis C, Mossavi-Sai S (1999) Acquired amegakaryocytic thrombocytopenia treated with allogeneic: BMT: a case report and review of the literature. *Bone Marrow Transplant* 24:1337-1341. [Crossref]
- Emmons RV, Reid DM, Cohen RL, Meng G, Young NS et al. (1996) Human thrombopoietin levels are high when thrombocytopenia is due to megakaryocyte deficiency and low when due to increased platelet destruction. *Blood* 87: 4068-4071. [Crossref]
- Patel TC, Moore SB, Pineda AA, Witzig TE (1996) Role of plasmapheresis in thrombocytopenic purpura associated with Walden Strom's macroglobulinemia. *Mayo Clin Proc* 71: 597-600. [Crossref]

- 22. Nel JD, Stevens K, Mouton A, Pretorius FJ (1983) Platelet-bound IgM in autoimmune thrombocytopenia. *Blood* 61: 119-124. [Crossref]
- 23. Chaudhary UB, Eberwine SF, Hege KM (2004) Acquired amegakaryocytic thrombocytopenia purpura and eosinophilic asciitis:

a long relapsing and remitting course. Am J Hematol 75: 146-150. [Crossref]