

Available online at www.sciencerepository.org

Science Repository



Case Report

Chronic Expansive Retroperitoneal Hematoma

Lorena Cambeiro Cabré^{1*}, Eulàlia Ballester Vázquez¹, Mireia Solans Solerdelcoll², Jose Ignacio Pérez García², Montserrat Clos Enríquez² and Jose Antonio González López²

¹Resident Doctor of General Surgery and Digestive System, Hospital de la Santa Creu i Sant Pau, Barcelona, Spain

²General Surgeon, Hospital de la Santa Creu i Sant Pau, Barcelona, Spain

ARTICLE INFO

Article history:

Received: 27 April, 2021

Accepted: 8 May, 2021

Published: 25 May, 2021

Keywords:

Hematoma

retroperitoneal

chronic expanding hematoma

ABSTRACT

Chronic expansive retroperitoneal hematoma is a hematoma that grows progressively sometime after the original trauma. It can appear in different locations. The mechanism of onset is unclear, but experimental evidence favours an inflammatory cause. For diagnostic imaging, magnetic resonance imaging is more useful than computed tomography (CT). However, it is difficult to differentiate it from other soft tissue tumors, sarcomas, actinomycosis or inflammatory pseudotumors, due to the uneven central uptake. Histopathological analysis of the lesion usually shows a dense fibrous tissue capsule containing numerous old clots without finding clear atypia or signs suggestive of malignancy. The treatment of choice is complete resection of the lesion (including the capsule), as incomplete treatments (such as drainage or curettage of the hematoma contents) may cause recurrence.

© 2021 Lorena Cambeiro Cabré. Hosting by Science Repository.

Introduction

It is a hematoma that grows progressively sometime after the original trauma, the cause of which is still unknown. It can appear in different locations (often simulating neoplasms) such as the head, thorax, abdomen, scrotum and extremities [1]. Cases appearing in the retroperitoneal cavity are rare, and only 7 patients have been reported to date (Table 1). Chronic expanding hematoma is considered to be one that gradually increases in size for more than one month and was first defined by Reid *et al.* in 1980 [2]. The mechanism of onset is unclear, but experimental evidence favours an inflammatory cause due to the irritant effects of blood and its degradation products, which cause repeated exudation or bleeding from capillaries in the granulation tissue. This inflammation causes an increase in the osmotic pressure of the vascular wall and bleeding from the capillaries so that the hematoma gradually increases.

For diagnostic imaging, magnetic resonance imaging is more useful than computed tomography (CT). In T2 phase this type of lesions present a characteristic sign called “mosaic sign” consisting of a mixture of hyper- and hypointense signals. It has also been seen that these hematomas

present a lower peripheral uptake which is believed to be due to a fibrous pseudocapsule and iron deposition [3]. Peripheral hyperuptake (due to the presence of capillaries at the margins of the hematoma) can be seen on CT scan. However, it is difficult to differentiate it from other soft tissue tumors, sarcomas, actinomycosis or inflammatory pseudotumors, due to the uneven central uptake. Histopathological analysis of the lesion usually shows a dense fibrous tissue capsule containing numerous old clots without finding clear atypia or signs suggestive of malignancy.

The treatment of choice is complete resection of the lesion (including the capsule), as incomplete treatments (such as drainage or curettage of the hematoma contents) may cause recurrence and bleeding of the capsule which is rich in blood vessels [2]. We describe below the case of a woman with chronic expansive retroperitoneal hematoma. As previously mentioned, there are only 7 cases described of this entity.

Clinical Case

A 90-year-old woman, with a history of arterial hypertension, who following a casual fall in 2018 is diagnosed with a hematoma at the level of the right psoas measuring 8.6x7.6x12cm (Figure 1) which was treated conservatively. Two years later, the patient presented abdominal pain in

*Correspondence to: Dra. Lorena Cambeiro Cabré, Resident Doctor of General Surgery and Digestive System, Hospital de la Santa Creu i Sant Pau, Calle Garcilaso, 130 Bajo Segunda, 08027, Barcelona, Spain; Tel: 616953336; E-mail: lcambeiro@santpau.cat

the right flank and a new CT scan was requested, showing a right retroperitoneal cystic lesion measuring 15x19x19.5cm (Figure 2) occupying the belly of the right psoas muscle, with a mass effect that displaces but does not infiltrate structures (laterally to the inferior vena cava, the colon and the right kidney cranially), which has increased in size with respect to the previous study. The lesion presents multiple septa and wall calcifications, with areas of higher density in the declivity region and raises several options: retroperitoneal pseudomyxoma, cystic

lymphangioma, mucinous cystadenoma, chronic expansive retroperitoneal hematoma, among others. Subsequently, a CT-guided biopsy of the lesion was performed (Figure 3) with the following pathological anatomy: hypocellular proliferation without atypia with abundant hyaline stroma, with areas of ischaemic necrosis and occasional microcalcification without observing lipomatous tissue or frank criteria of malignancy. Finally, conservative management was decided given the advanced age of the patient.

Table 1: Reported cases of chronic expansive retroperitoneal hematoma.

Author	Patient age (years)	Patient sex	Site of the hematoma	Hematoma size (cm)
Kaneko <i>et al.</i> [1]	34	F	Above the right kidney	12
Hamada <i>et al.</i> [4]	65	M	At the right iliac fossa	8
Irisawa <i>et al.</i> [5]	70	M	Below the right kidney	18
Yamasaki <i>et al.</i> [6]	53	M	Above the left kidney	12
Yamada <i>et al.</i> [7]	59	M	Above the left kidney	12
Ried <i>et al.</i> [2]	79	M	At the right iliac fossa	NA
Ried <i>et al.</i> [2]	NA	NA	NA	8
Syuto <i>et al.</i> [8]	69	M	Below the left kidney	20

F: female, M: male, NA: data not available.



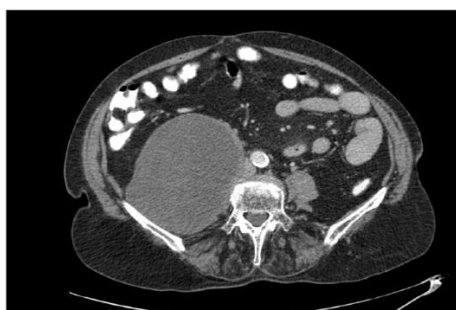

Figure 1: Hematoma of the right psoas.

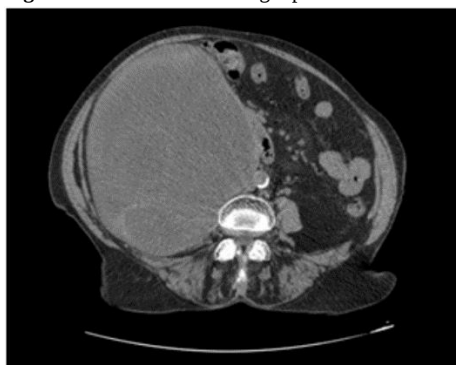

Figure 2: Right retroperitoneal cystic lesion.



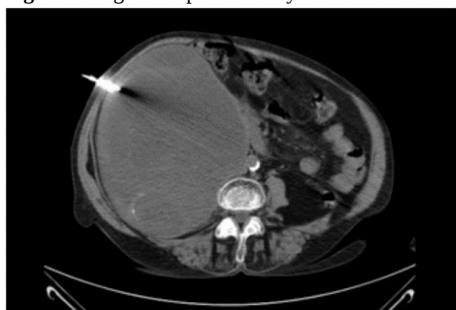

Figure 3: CT-guided biopsy of the lesion.

REFERENCES

1. Kaneko G, Shirakawa H, Kozakai N, Hara S, Nishiyama T et al. (2009) [A case of chronic expanding hematoma in retroperitoneal space]. *Hinyokika Kyo* 55: 603-606. [[Crossref](#)]
2. Reid JD, Kommareddi S, Lankerani M, Park MC (1980) Chronic expanding hematomas. A clinicopathologic entity. *JAMA* 244: 2441-2442. [[Crossref](#)]
3. Aoki T, Nakata H, Watanabe H, Maeda H, Toyonaga T et al. (1999) The radiological findings in chronic expanding hematoma. *Skeletal Radiol* 28: 396-401. [[Crossref](#)]
4. Hamada K, Myoui A, Ueda T, Higuchi I, Inoue A et al. (2005) FDG-PET imaging for chronic expanding hematoma in pelvis with massive bone destruction. *Skeletal Radiol* 34: 807-811. [[Crossref](#)]
5. Irisawa M, Tsukuda S, Amanuma M, Heshiki A, Kuroda I et al. (2005) Chronic expanding hematoma in the retroperitoneal space: a case report. *Radiat Med* 23: 116-120. [[Crossref](#)]
6. Yamasaki T, Shirahase T, Hashimura T (2005) Chronic expanding hematoma in the psoas muscle. *Int J Urol* 12: 1063-1065. [[Crossref](#)]
7. Yamada T, Ishibashi T, Saito H, Sato A, Matsuhashi T et al. (2003) Case report: chronic expanding hematoma in the adrenal gland with pathological correlations. *J Comput Assist Tomogr* 27: 354-356. [[Crossref](#)]
8. Syuto T, Hatori M, Masashi N, Sekine Y, Suzuki K (2013) Chronic expanding hematoma in the retroperitoneal space: a case report. *BMC Urol* 13: 60. [[Crossref](#)]