

Available online at [www.sciencerepository.org](http://www.sciencerepository.org)

Science Repository



## Case Report

# Accidental Ingestion of a Plastic Water Bottle Cap

**Christos Tsalikidis<sup>1</sup>, Christina Nikolaou<sup>1</sup>, Panagoula Oikonomou<sup>1\*</sup>, Konstantinos Frigkas<sup>2</sup>, Konstantinos Romanidis<sup>1</sup>, Christos Kavazis<sup>1</sup>, Giasar Chasan<sup>1</sup>, Athanasia Mitsala<sup>1</sup> and Michalis Pitiakoudis<sup>1</sup>**

<sup>1</sup>2<sup>nd</sup> Department of Surgery and Laboratory of Experimental Surgery, Faculty of Medicine, Democritus University of Thrace, Alexandroupolis, Greece

<sup>2</sup>Department of Radiology and Medical Imaging, University General Hospital of Alexandroupolis, Alexandroupolis, Greece

### ARTICLE INFO

#### Article history:

Received: 24 December, 2020

Accepted: 11 January, 2021

Published: 30 January, 2021

#### Keywords:

CT imaging

plastic water bottle cap

ingested foreign objects

gastrointestinal surgery

single incision laparoscopic surgery

laparotomy conversion

### ABSTRACT

A 78-year-old male was turned up to the emergency room with a 5-day history of vomiting, diffuse abdominal pain, and altered bowel habits. After physical examination, routine blood tests, chest, and abdominal radiographs, as well as an abdominal ultrasound had been contacted to examine his ongoing symptoms, a serious intestinal obstruction was revealed. Bowel obstruction is interrelated with his medical history, as he suffered from inoperable prostate cancer. A CT scan was performed to exclude an associated complication. A plastic, 3cm diameter, water bottle cap was in the ileum revealed with no evidence of perforation or collection. A colonoscopy by an experienced endoscopist failed to reach and retrieve the plastic water bottle cap. Finally, the plastic water bottle cap was removed through an enterotomy. Even if a careful history taking can give a clue for diagnosis, the cause of bowel obstruction could be a surprise.

© 2021 Panagoula Oikonomou. Hosting by Science Repository.

### Introduction

An ingested foreign body constitutes a gastrointestinal emergency and causing significant morbidity and mortality. Children, denture-wearing adults, prisoners, and patients with psychiatric disorders seem to be vulnerable to foreign body ingestion [1]. Foreign bodies could be ingested or inserted accidentally or intentionally [2]. In many cases, foreign bodies pass through the gastrointestinal tract spontaneously without any problem. Usually, an ingested foreign body can pass through the small intestine without serious consequences and be excreted in the feces. On the other hand, 10-20% of them will have to be removed endoscopically, and about 1% will require surgery [2]. Complications such as perforation hemorrhage or obstruction are required surgical treatment. Small-bowel obstruction is a non-common complication [3]. A wide range of ingested foreign objects have been described. Unfortunately, the morphology of these items is not usually recognized during ultrasonography or CT imaging. In this case report, we describe the diagnosis and management of a patient with senile dementia with a small bowel obstruction due to the ingestion of an unusual foreign body, a plastic water bottle cap.

### Case Presentation

A 78-year-old male with a background of inoperable prostate cancer and dementia was admitted to our hospital with bilious vomiting for 5 days. He had not evacuated his bowels for 2 days. Despite the disorientation of his mental capabilities, he was able to communicate verbally and display a partial medical history. His vital signs were normal. The examination was unremarkable, including his abdomen, which was soft with a sense of distension. Rectal examination showed no significant abnormalities. His routine blood tests, including full blood count, electrolytes, liver function tests, and amylase levels, were in the normal range. However, urea and creatinine were influenced. C-reactive protein (CRP) was 21 mg/L. Chest and abdominal radiographs were taken, which did not show free air in the subdiaphragmatic area but showed air-fluid levels (Figure 1).

A day after admission, an abdominal ultrasound scan demonstrated gross faecal loading and no collection of fluid in the pouch of Douglas. Continuously, a surgical review was carried out. The abdominal examination revealed a hard, distended abdomen with metallic bowel

\*Correspondence to: Panagoula Oikonomou, 2<sup>nd</sup> Department of Surgery and Laboratory of Experimental Surgery, Faculty of Medicine, Democritus University of Thrace, Dragana, Alexandroupolis 68100, Greece; Tel: +306985577973; E-mail: [pen.ek@hotmail.com](mailto:pen.ek@hotmail.com)

sounds. The surgical team considered bowel obstruction as the cause of bilious vomiting and asked for an abdominal CT scan (Figures 2A & 2B). An abdominal CT scan was carried out without the usage of contrast substance due to the kidney insufficiency. Multiple dilated small bowel loops with a transition point in the terminal ileum were indicated and a plastic 3cm diameter water bottle cap was identified.



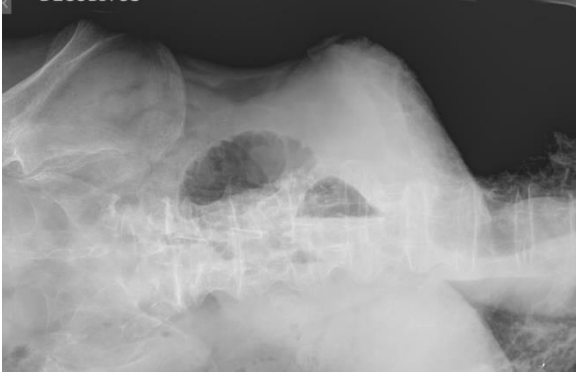

**Figure 1:** Abdominal radiograph demonstrating dilated small bowel with air-fluid levels.



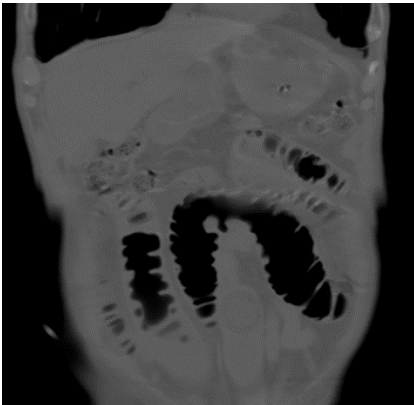

A



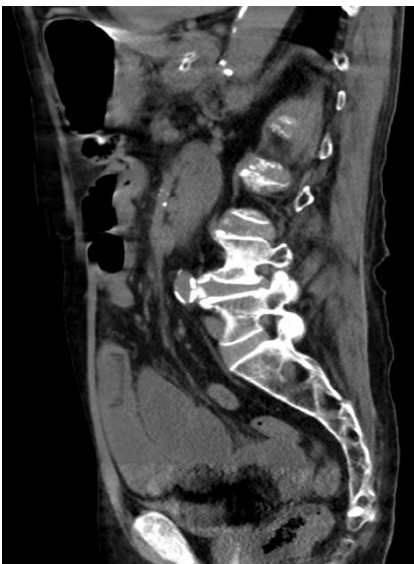

B

**Figure 2:** A) & B) Abdominal CT scan demonstrating distal small bowel obstruction caused by a plastic 3 cm water bottle cap.

Attempts of endoscopic localization and removal were unsuccessful and a surgical management was necessary. Subsequently, an initial laparoscopic approach with a single incision was decided. A small

umbilical incision under direct visualization to enter the abdominal cavity was created, followed by the introduction of a blunt trocar. Pneumoperitoneum is then rapidly created. An abdominal overview was actualized. The foreign body was identified in the terminal ileum. Due to difficulties, a laparoscopic removal could not become. A part of the small intestine came out of the abdominal cavity. Finally, the plastic water bottle cap was removed through a longitudinal enterotomy (Figure 3). The inflammation indexes were reduced. The patient made a quick and good recovery with a nice aesthetic outcome. He was discharged home 3 days postoperatively.



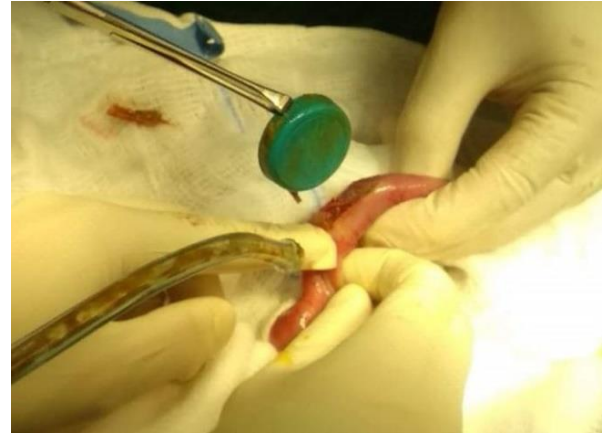

**Figure 3:** The plastic water bottle cap was removed through a longitudinal enterotomy.

## Discussion

Ingestion of foreign bodies is relatively common in elderly people and people with dementia. The majority of them does not display intestinal obstruction due to the small size of the ingested objects. Small-bowel obstruction is an uncommon complication of the ingested foreign body because the foreign body can cross the whole small intestine and be excreted in the feces [3]. More cases in literature support that foreign bodies can pass to the distal ileum [4]. Depending on the localization of the foreign object, some patients are requiring endoscopic removal. On the other hand, other patients will be finally operated, due to either toxic foreign body ingestion or complications presence [3]. An aggressive surgical approach to intestinal obstruction in the pediatric disabled or mentally retarded population is recommended [5]. Ingestion of whole plastic water bottle cap as the cause for small bowel obstruction in the elderly has been reported once before [6]. Our case highlights that bowel obstruction in the elderly with cancer may happen due to foreign bodies. A surgical approach, laparotomy or laparoscopy, is useful not only to correct the possible complications but also to definitively clarify the diagnosis [7].

This is an unusual clinical presentation of subacute partial small intestinal obstruction. The use of a single incision laparoscopic surgery-assisted technique in the removal of an ingested foreign body proves to be quick as the duration of the procedure was less than an hour and safe as there was no bleeding. Furthermore, the retrieval of masses or foreign objects via the umbilical port or a single incision will succeed with less postoperative pain and a faster retrieval time [8]. Subsequently, even a conversion of a single-incision laparoscopic surgery in a small incision laparotomy seems to prove to be safe and feasible and provides a quick recovery with a good cosmetic outcome [9].

### Acknowledgement

We would like to thank the hospital staff who took part in the care of the patient.

### Conflicts of Interest

None.

### REFERENCES

1. Ginsberg GG (1995) Management of ingested foreign objects and food bolus impactions. *Gastrointest Endosc* 41: 33-38. [[Crossref](#)]
2. Mosca S, Manes G, Martino R, Amitrano L, Bottino V et al. (2001) Endoscopic management of foreign bodies in the upper gastrointestinal tract: report on a series of 414 adult patients. *Endoscopy* 33: 692-696. [[Crossref](#)]
3. Serour F, Witzling M, Frenkel Laufer D, Gorenstein A (2008) Intestinal obstruction in an autistic adolescent. *Pediatr Emerg Care* 24: 688-690. [[Crossref](#)]
4. Quintana JF, Walker RN, McGeehan A (2008) Child with Small Bowel Obstruction and Perforation Secondary to Ileal Bezoar. *Pediatr Emerg Care* 24: 99-101. [[Crossref](#)]
5. Burstein I, Steinberg R, Zer M (2000) Small bowel obstruction and covered perforation in childhood caused by bizarre bezoars and foreign bodies. *Isr Med Assoc J* 2: 129-131. [[Crossref](#)]
6. Nijhawan S, Rai RR (1992) Management of bottle cap ingestion. *Indian J Gastroenterol* 11: 147-148. [[Crossref](#)]
7. Parisi A, Maccarone P, Parisi G, Anastasi G, Basile G (2002) Voluntary or accidental ingestion of foreign bodies: clinical considerations in 142 cases. *Chir Ital* 54: 501-505. [[Crossref](#)]
8. Wong LFA, Anglim B, Wahab NA, Gleeson N (2017) A review of the open laparoscopic Hasson technique and retrieval of adnexal specimen via umbilicus. *J Obstet Gynaecol* 37: 487-491. [[Crossref](#)]
9. Zhu R, Jian Z, Yu H (2018) Transumbilical single-incision laparoscopic-assisted technique for removal of ileocecal foreign body. *Wideochir Inne Tech Maloinwazyjne* 13: 266-269. [[Crossref](#)]